

## Cigarette smoke and HIV synergistically affect lung pathology in cynomolgus macaques

Hitendra S. Chand, ... , Shilpa Buch, Mohan Sopori

*J Clin Invest.* 2018. <https://doi.org/10.1172/JCI121935>.

**Concise Communication** [In-Press Preview](#) [AIDS/HIV](#) [Pulmonology](#)

In the era of combined antiretroviral therapy (cART), lung diseases such as chronic bronchitis (CB) and COPD are common among persons living with HIV (PLWH), particularly smokers. Although smoking is highly prevalent among PLWH, HIV may be an independent risk factor for lung diseases; however, the role of HIV and cigarette smoke (CS) and their potential interaction in the development of chronic lung diseases among PLWH has not been delineated. To investigate this interaction, cynomolgus macaques were exposed to CS and/or simian-adapted human immunodeficiency virus (SHIV) and treated with cART. The development of CB and the lung functions were evaluated following CS±SHIV treatment. The results showed that in the lung, SHIV was a strong independent risk factor for goblet cell metaplasia/hyperplasia and mucus formation, MUC5AC synthesis, loss of tight junction proteins, and increased expression of Th2 cytokines/transcription factors. In addition, SHIV and CS synergistically reduced the lung function and increased the extrathoracic tracheal ring thickness. Interestingly, SHIV-infection generated significant numbers of HIV-gp120<sup>+</sup> epithelial cells (HGEs) in small airways and alveoli and their numbers doubled in CS+SHIV-infected lungs. We conclude that even with cART, SHIV independently induces CB and pro-COPD changes in the lung and the effects are exacerbated by CS.

**Find the latest version:**

<https://jci.me/121935/pdf>



# Cigarette smoke and HIV synergistically affect lung pathology in cynomolgus macaques

**Authors:** Hitendra S. Chand<sup>1,2</sup>, Rodrigo Vazquez-Guillamet<sup>3</sup>, Christopher Royer<sup>1</sup>, Karin Rudolph<sup>1</sup>, Neerad Mishra<sup>1</sup>, Shashi P Singh<sup>1</sup>, Shah S Hussain<sup>2</sup>, Edward Barrett<sup>1</sup>; Shannon Callen<sup>4</sup>, Siddappa N. Byrareddy<sup>4</sup>, Maria Cristina Vazquez Guillamet<sup>3</sup>, Jawad Abukhalaf<sup>3</sup>, Aryaz Sheybani<sup>3</sup>, Vernat Exil<sup>3</sup>, Veena Raizada<sup>3</sup>, Hemant Agarwal<sup>3</sup>, Madhavan Nair<sup>2</sup>, Francois Villinger<sup>5</sup>, Shilpa Buch<sup>4</sup> and Mohan Sopori<sup>1€</sup>

**Affiliations:** <sup>1</sup>Lovelace Respiratory Research Institute, Albuquerque, NM 87108, USA.

<sup>2</sup>Herbert Wertheim College of Medicine, Florida International University, Miami, FL 33199, USA.

<sup>3</sup>University of New Mexico Health Sciences Center, Albuquerque, NM 87131, USA.

<sup>4</sup>University of Nebraska Medical Center, Omaha, NE 68198, USA.

<sup>5</sup>New Iberia Research Center, University of Louisiana at Lafayette, New Iberia, LA 70562, USA.

**€Corresponding Author:**

Mohan Sopori,  
Lovelace Respiratory Research Institute,  
2425 Ridgecrest Dr SE,  
Albuquerque, NM 87108, USA  
Ph - 505-348-9440  
Email - [msopori@lrri.org](mailto:msopori@lrri.org)

**Word Count** – 3,977 (excluding Author Contributions)

**Conflict of Interest** – Authors declare that no conflict of interest exists.

## **Abstract**

In the era of combined antiretroviral therapy (cART), lung diseases such as chronic bronchitis (CB) and COPD are common among persons living with HIV (PLWH), particularly smokers. Although smoking is highly prevalent among PLWH, HIV may be an independent risk factor for lung diseases; however, the role of HIV and cigarette smoke (CS) and their potential interaction in the development of chronic lung diseases among PLWH has not been delineated. To investigate this interaction, cynomolgus macaques were exposed to CS and/or simian-adapted human immunodeficiency virus (SHIV) and treated with cART. The development of CB and the lung functions were evaluated following CS±SHIV treatment. The results showed that in the lung, SHIV was a strong independent risk factor for goblet cell metaplasia/hyperplasia and mucus formation, MUC5AC synthesis, loss of tight junction proteins, and increased expression of Th2 cytokines/transcription factors. In addition, SHIV and CS synergistically reduced the lung function and increased the extrathoracic tracheal ring thickness. Interestingly, SHIV-infection generated significant numbers of HIV-gp120<sup>+</sup> epithelial cells (HGECs) in small airways and alveoli and their numbers doubled in CS+SHIV-infected lungs. We conclude that even with cART, SHIV independently induces CB and pro-COPD changes in the lung and the effects are exacerbated by CS.

## Introduction

Although cART has dramatically improved the life span of persons living with HIV (PLWH) and transformed the infection to more or less a medically manageable chronic disease (1), the incidence of chronic lung diseases including chronic bronchitis (CB) and chronic obstructive pulmonary disease (COPD) is high in PLWH (2, 3). While the incidence of asthma among HIV-seropositive children is high (4), the frequency of asthma in adult PLWH is debatable (5, 6). Generally, non-infectious chronic lung diseases are associated/affected by CS (7, 8) and, smoking is highly prevalent among PLWH (9, 10). Epidemiological data suggest HIV as an independent risk factor for COPD (11, 12) and CS and lung infections synergize to promote COPD (13). Thus, interaction between CS and HIV may affect development of obstructive lung diseases in PLWH smokers.

CB or chronic mucus hypersecretion (CMH) (14), results from mucus overproduction by goblet cells, leading to airway obstruction and decline in lung function (15, 16). COPD encompasses a spectrum of diseases including CB, reduced lung function, and emphysema and its severity is linked to CMH (17). We have shown that, even after well-controlled viremia, SIV- and HIV-infected lungs contain large numbers of mucous<sup>+</sup>gp120<sup>+</sup>-immunoreactive cells (18). Moreover, exposure of normal human bronchial epithelial (NHBE) cells to  $\sim 8 \times 10^{-11}$  M HIV-gp120 induces CXCR4- and nicotinic acetylcholine receptor-dependent mucus production and goblet cell hyperplasia (18), suggesting a potential interaction between CS and HIV in CB development. Furthermore, HIV may infect NHBE cells either unproductively (19) or productively (20). Therefore, we investigated the interaction between CS and SHIV infection in the development of lung diseases in cynomolgus macaques.

## Results and Discussion

Cynomolgus macaques were exposed to CS for 27 wks and/or SHIV infection for 16 wks to obtain four experimental groups: Fresh air control (FA), CS-exposed (CS), SHIV-infected (SHIV), and CS+SHIV (see Supplemental Methods and Supplemental Figure 1). All SHIV-infected macaques received daily cART starting at 2 wks post infection until sacrifice. To determine the nature of lung cells that are affected by CS and SHIV, we enumerated HIV-gp120<sup>+</sup> and pCK<sup>+</sup> (epithelial cell marker) double-positive cells (i.e., HGECs) in the small airways and alveoli. While SHIV-infected animals had 9.0±1.1% and 15.8±1.6% HGECs in the airways (Figure 1A) and in alveoli (Figure 1B), respectively, CS nearly doubled the number in both airways and alveoli to 19.0±2.2% and 29.6±2.6%, respectively (Figure 1A and 1B). To analyze the effects of CS on viral replication, at 2-wk post-infection, plasma viral titers were measured, which didn't differ significantly ( $p=0.088$ ) between SHIV ( $\sim 1.8 \times 10^7$  copies/ml) and CS+SHIV ( $\sim 2.5 \times 10^7$  copies/ml) (Figure 1C). After 14 weeks of cART, the viral titers in SHIV and CS+SHIV dropped by >99.9% ( $\sim 8 \times 10^3$  copies/ml); viral titers in bronchoalveolar lavage (BAL) were also similar (Figure 1C). At 4 wks post-infection, while the body weight of SHIV-infected and CS-exposed didn't differ ( $p = 0.09$ ), CS+SHIV animals had significantly lower body weight than CS alone ( $p = 0.02$ ). Following cART, CS+SHIV animals started regaining the body weight and, at 3 weeks before sacrifice, their weights did not differ significantly from CS (Figure 1D). These results suggest: (a) cynomolgus macaques are extremely sensitive to SHIV<sub>89.6</sub> infection; (b) the viral replication is sensitive to cART (viral loads decrease by >99.9%); (c) even after successful cART, SHIV infection induces HGECs in small airways and alveoli; and (d) the number of HGECs nearly doubles in animals chronically exposed to CS. However, presently we have no direct evidence suggesting that gp120 is synthesized by the gp120-immunoreactive epithelial cells. Nonetheless, the results support our earlier observation that PLWH lungs contain large numbers of HGECs (18) and it is likely that CS increases HGECs by either promoting HIV infection of epithelial cells or inhibiting the clearance of gp120<sup>+</sup>-epithelial cells.

Moreover, CS+SHIV affected the cellularity in BAL and the lung. Thus, compared to FA, BAL from CS+SHIV animals had significantly higher cell numbers (Supplementary Figure 2A) and neutrophil count (Supplementary Figure 2C). Similarly, CS+SHIV animals exhibited markedly higher peribronchial, parenchymal, and perivascular lymphoid aggregates in the lung (Supplementary Figure 3). Thus, CS and SHIV infection synergistically affect lung pathology.

Smoking is a paramount risk factor for CMH that leads to CB, decline in lung function, COPD, and asthma (8, 15, 21-23). Although smoking is highly prevalent in PLWH, epidemiological evidence suggests HIV as an independent risk factor for CB and COPD (11, 12). MUC5AC and MUC5B are the two major secretory mucins in the airways that contribute to CMH and development of obstructive lung diseases (17, 22). When analyzed by qRT-PCR, compared to FA, *MUC5AC* mRNA was strongly upregulated by CS and SHIV and increased synergistically by CS+SHIV (Figure 2A, left panel); however, none of the treatments affected *MUC5B* levels (Figure 2A, right panel). Similarly, immunostaining of lung sections showed increased MUC5AC (Figure 2B) but not MUC5B (Figure 2C) in response to CS or SHIV. Moreover, Alcian-blue and Periodic acid Schiff's reagent (AB-PAS) staining indicated that SHIV and CS independently promoted goblet cell hyperplasia and CS+SHIV dramatically exacerbated the response (Figure 2D). In airways, MUC5AC and MUC5B expression is restricted to goblet cells and submucosal glands, respectively; MUC5B is critical for mucociliary clearance and antibacterial responses, while MUC5AC is overexpressed in allergic and obstructive lung diseases (24). In humans MUC5AC and MUC5B are not regulated synchronously (24); thus, the effects of CS and/or SHIV appear localized primarily to goblet cells. Indeed, some MUC5AC-positive cells are also HIV gp-120 immunoreactive (Figure 2B).

Differentiation of airway goblet cells requires interplay between several transcription factors. SAM-pointed domain-containing Ets-like factor (SPDEF) and forkhead box protein A3 (FOXA3)

are selectively expressed by airway epithelial cells and stimulate mucus production, goblet cell hyperplasia/metaplasia, and proasthmatic cytokines like IL-13 and IL-4 (25). Using ELISA, we found that compared to FA, IL-13 levels are significantly upregulated in CS-exposed and SHIV-infected lungs ( $p < 0.01$ ); CS+SHIV further increased the expression of IL-13 significantly (Supplemental Figure 4A). While the *FOXA3* and *SPDEF* are upregulated, the expression of *FOXA2* that inhibits goblet cell and Th2 responses, is downregulated in asthma and COPD patients (26-29). To assess the effects of CS±SHIV on these transcription factors, we determined the *SPDEF*, *FOXA3*, and *FOXA2* mRNA levels by qRT-PCR (Supplemental Figure 4B). CS and SHIV independently increased *SPDEF* and *FOXA3* expression, which is increased further in CS+SHIV lungs. Interestingly, *FOXA2* expression was independently reduced by CS and SHIV, and was essentially absent in CS+SHIV lungs. Thus, changes in the airway goblet cell differentiation, prompted by CS and SHIV, parallel the expression of transcription factors and cytokines that regulate mucous responses. Moreover, in human airways, IL-13 is a potent stimulator of MUC5AC but not MUC5B (24). Therefore, it is likely that SHIV infection and CS increases IL-13 expression, which promotes MUC5AC, CMH and obstructive lung diseases. Although changes in IL-13, goblet cell hyperplasia, *FOXA2*, *FOXA3*, and *SPDEF* are compatible with pro-asthmatic responses, we have no direct evidence of asthma in these animals.

Given the extent of goblet cell hyperplasia in CS+SHIV airways, it was likely that the combination compromised the airway epithelial barrier that is dependent on the interaction of tight junction proteins such as occludin (OCLN) and cytosolic scaffolding proteins, zonula occludins 1 or ZO-1 (30). Therefore, we stained airway sections for OCLN and ZO-1 and as shown in Figure 3A, the airway epithelium expressed double positive (OCLN<sup>+</sup>ZO-1<sup>+</sup>) cells in FA; however, CS and SHIV reduced the expression of OCLN and ZO-1 and the changes in the epithelial architecture were clearly evident by DIC (differential interference contrast images) and montage images of the immunohistographs (Figure 3A). Amounts of OCLN (Figure 3B) and ZO-

1 (Figure 3C) were decreased independently by CS and SHIV, but the reduction was more prominent in CS+SHIV. Thus, CS and SHIV synergize to compromise the airway tight junctions that are critical in inflammatory lung diseases (31). Analysis of *OCLN* mRNA by qRT-PCR (Figure 3D) indicated that, while SHIV downregulated *OCLN* expression, CS independently did not significantly affect the expression, and CS+SHIV was not significantly lower than SHIV alone. Therefore, CS does not affect the transcription of tight-junction proteins but may affect their expression post-translationally such as phosphorylation (32).

Increased airflow limitation is an early sign of obstructive lung diseases such as COPD (33) and decreased forced expiratory volume at 1 second ( $FEV_1$ ) reflects airflow obstruction in humans; however, in smaller animals (e.g., cynomolgus macaques), FEV at shorter times is more reproducible (34). We measured  $FEV_{0.1}$  and  $FEV_{0.15}$  at baseline and at 1 week prior to sacrifice. At baseline,  $FEV_{0.1}$  and  $FEV_{0.15}$  values were comparable (data not shown); however, while  $FEV_{0.1}$  of FA, CS, and SHIV animals did not change over time – reflecting increased lung volumes in growing animals, the values were significantly lower in CS+SHIV (Figure 4A). Similar results were observed for  $FEV_{0.15}$  (data not shown). Thus CS+SHIV cooperate to induce airflow limitations compatible with the development of COPD-like changes.

CB and decreased  $FEV_1$  are directly related to increases in air wall thickness (35) and ultrasound (US) has been successfully used to visualize changes in upper airways structures (36). The epithelia of the cartilaginous airways are composed of mucosal glands, ciliated cells and goblet cells, and goblet cells are the commonest in the cephalad part of the trachea (37). Changes in extrathoracic proximal (subglottic) tracheal cartilage ring size have been reported in animal models and human adults with cystic fibrosis (38, 39). We sought to determine by US imaging whether SHIV and/or CS altered the thickness of the tracheal wall at the level of the tracheal rings (TRs). Longitudinal views of the sagittal plane that spanned from the lower margin

of the larynx up to the trachea inferiorly were recorded at 27 wks of CS exposure and offered the best anatomical details (Figure 4B). Mean thickness of tracheal rings (mTR) encompassing the first, second and third tracheal rings (TR) and the mean size of intertracheal space between the tracheal rings TR1 and TR2, and TR2 and TR3 were measured and normalized to body weights. Results suggested that none of the treatments caused significant changes in the size of tracheal spaces (data not shown); however, mTR of CS+SHIV was significantly higher than CS alone ( $p = 0.02$ ) and was not significantly higher than SHIV alone ( $p = 0.07$ ) (Figure 4C). These data suggest that CS+SHIV synergize to stimulate structural changes in the airways that are visualized by US in cynomolgus macaques. Moreover, linear regression analysis, suggested a significant correlation between the number of airway mucous cells and the mean tracheal wall thickness (Figure 4D). COPD in HIV-infected patients is underdiagnosed (40) and, although COPD is a progressive disease, early stage interventions may reduce the rate of lung function decline and improve mortality (41). Although we have not done any human testing, it is possible that US of tracheal rings have a potential to monitor CMH/COPD-like changes in PLWH.

Persistent bacterial (42) and viral (43) lung infections have been proposed as COPD inducers. Adenovirus EA1 expression was correlated to accelerated COPD/emphysema in smokers but not in nonsmokers (44); however, to our knowledge, there are no published reports directly linking viral infection alone to the development of CB/COPD. Differing life styles, lung infections, and nearly ubiquitous smoking in PLWH make it difficult to analyze the respiratory effects of HIV; however, epidemiological studies suggest HIV-infection as an independent risk factor for obstructive lung diseases (3, 45, 46). This study provides clear experimental evidence of HIV as an independent risk factor for development of CB- and COPD-like changes in the lung. In addition, changes in the epithelial barrier and upper airway structures underscore the inference that the lung undergoes COPD-like changes in response to CS or SHIV-infection that are accelerated in animals exposed to CS+SHIV. Furthermore, the results suggest that the lung

may be an important HIV reservoir and chronic HIV infection, even after cART, promotes obstructive changes in the lung. If so, PLWH smokers are at much higher risk of developing non-infectious chronic lung conditions than PLWH nonsmokers.

## **Methods**

For more details, see Supplemental Methods

### **Statistical Analysis**

Statistical methods have been described in Supplemental Methods. Briefly, grouped results were expressed as mean  $\pm$  SEM and p values  $\leq 0.05$  were considered significant.

### **Study Approval**

The animals were housed at the Primate Facility of Lovelace Respiratory Research Institute, Albuquerque, NM in accordance with the Guidelines from the Association for the Assessment and Accreditation for Laboratory Animal Care International. All experimental protocols carried out on these macaques were approved by the Institutional Animal Care and Use Committee.

## **Author Contributions**

HSC performed the sample analysis, analyzed the data and wrote the manuscript; RV-G, CR, KR, and NM performed the study and analyzed the data; SPS, SSH and SNB performed the sample analysis and analyzed the data; EB, SC, FV and SB analyzed the data; MS designed the studies, analyzed the data and wrote the manuscript. All authors reviewed the manuscript.

## **Acknowledgments**

We thank the staff and veterinarians of the Inhalation Core facility and Dr. Julie Hutt (Histology Core) of Lovelace Respiratory Research Institute for helping us to carry out these studies. This work was supported by NIH RO1 HL 125000 grant. HSC and SSH acknowledge the support by NIH R21AI117560, R01DA040537 (MN) and R01DA03783 (MN) grants and American Lung Association RG306208 grant.

## References

1. Niaura R, et al. Human immunodeficiency virus infection, AIDS, and smoking cessation: the time is now. *Clin Infect Dis*. 2000;31(3):808-812.
2. George MP, et al. Respiratory symptoms and airway obstruction in HIV-infected subjects in the HAART era. *PLoS One*. 2009;4(7):e6328.
3. Crothers K, et al. HIV infection and risk for incident pulmonary diseases in the combination antiretroviral therapy era. *Am J Respir Crit Care Med*. 2011;183(3):388-395.
4. Foster SB, et al. Increased incidence of asthma in HIV-infected children treated with highly active antiretroviral therapy in the National Institutes of Health Women and Infants Transmission Study. *J Allergy Clin Immunol*. 2008;122(1):159-165.
5. Gingo MR, et al. Human immunodeficiency virus-associated obstructive lung diseases. *Clin Chest Med*. 2013; 34(2):273-282.
6. Drummond MB, et al. Obstructive lung diseases in HIV: A clinical review and identification of key future research needs. *Semin Respir Crit Care Med*. 2016;37(2):277-288.
7. Forey BA, et al. Systematic review with meta-analysis of the epidemiological evidence relating smoking to COPD, chronic bronchitis and emphysema. *BMC Pulm Med*. 2011;11:36.
8. McLeish AC, Zvolensky MJ. Asthma and cigarette smoking: a review of the empirical literature. *J Asthma*. 2010;47(4):345-361.
9. Kwong J, Bouchard-Miller K. Smoking cessation for persons living with HIV: a review of currently available interventions. *J Assoc Nurses AIDS Care*. 2010;21(1):3-10.
10. Browning KK, et al. Tobacco use and cessation in HIV-infected individuals. *Clin Chest Med*. 2013;34(2):181-190.
11. Diaz PT, et al. Increased susceptibility to pulmonary emphysema among HIV-seropositive smokers. *Ann Intern Med*. 2000;132(5):369-372.
12. Crothers K, et al. Increased COPD among HIV-positive compared to HIV-negative veterans. *Chest*. 2001;130(5):1326-1333.
13. Donaldson GC, et al. Relationship between exacerbation frequency and lung function decline in chronic obstructive pulmonary disease. *Thorax*. 2002;57(10):847-852.
14. Wedzicha JA. Airway Mucins in Chronic Obstructive Pulmonary Disease. *N Engl J Med*. 2017;377(10):986-987.
15. Kim V, Criner GJ. Chronic bronchitis and chronic obstructive pulmonary disease. *Am J Respir Crit Care Med*. 2013; 187(3):228-237.

16. Fahy JV, Dickey BF. Airway mucus function and dysfunction. *N Engl J Med*. 2010;363(23):2233-2247.
17. Kesimer M, et al. Airway Mucin Concentration as a Marker of Chronic Bronchitis. *N Engl J Med*. 2017;377(10):911-922.
18. Gundavarapu S, et al. Role of nicotinic receptors and acetylcholine in mucous cell metaplasia, hyperplasia, and airway mucus formation in vitro and in vivo. *J Allergy Clin Immunol*. 2012;130(3):770-780 e711.
19. Brune KA, et al. HIV impairs lung epithelial integrity and enters the epithelium to promote chronic lung inflammation. *PLoS One*. 2016;11(3):e0149679.
20. Chinnapaiyan S, et al. HIV infects bronchial epithelium and suppresses components of the mucociliary clearance apparatus. *PLoS One*. 2017;12(1):e0169161.
21. Vestbo J. Epidemiological studies in mucus hypersecretion. *Novartis Found Symp*. 2002;248:3-12; discussion 12-19, 277-282.
22. Ha EV, Rogers DF. Novel therapies to inhibit mucus synthesis and secretion in airway hypersecretory diseases. *Pharmacology*. 2016;97(1-2):84-100.
23. Allinson JP, et al. The presence of chronic mucus hypersecretion across adult life in relation to chronic obstructive pulmonary disease development. *Am J Respir Crit Care Med*. 2016;193:662-672.
24. Bonser LR, Erle DJ. Airway mucus and asthma: The role of MUC5AC and MUC5B. *J Clin Med*. 2017; 6(12). pii: E112 Review.
25. Rajavelu P, et al. Airway epithelial SPDEF integrates goblet cell differentiation and pulmonary Th2 inflammation. *J Clin Invest*. 2015;125(5):2021-2031.
26. Chen G, et al. Foxa3 induces goblet cell metaplasia and inhibits innate antiviral immunity. *Am J Respir Crit Care Med*. 2014;189(3):301-313.
27. Tang X, et al. Foxa2 regulates leukotrienes to inhibit Th2-mediated pulmonary inflammation. *Am J Respir Cell Mol Biol*. 2013;49(6):960-970.
28. Park SW, et al. Distinct roles of FOXA2 and FOXA3 in allergic airway disease and asthma. *Am J Respir Crit Care Med*. 2009;180(7):603-610.
29. Song J, et al. Aberrant DNA methylation and expression of SPDEF and FOXA2 in airway epithelium of patients with COPD. *Clin Epigenetics*. 2017;9:42.
30. Mitchell LA, et al. Junctional adhesion molecule A promotes epithelial tight junction assembly to augment lung barrier function. *Am J Pathol*. 2015;185(2):372-386.

31. Wittekindt OH. Tight junctions in pulmonary epithelia during lung inflammation. *Pflugers Arch.* 2017;469(1):135-147.
32. Raleigh DR, et al. Occludin S408 phosphorylation regulates tight junction protein interactions and barrier function. *J Cell Biol.* 2011,193(3):565-582.
33. Hogg JC, et al. The nature of small-airway obstruction in chronic obstructive pulmonary disease. *N Engl J Med.* 2004;350(26):2645-2653.
34. Kling HM, et al. Trimethoprim-sulfamethoxazole treatment does not reverse obstructive pulmonary changes in pneumocystis-colonized nonhuman primates with SHIV infection. *J Acquir Immune Defic Syndr.* 2014;65(4):381-389.
35. Kim V, et al. Clinical and computed tomographic predictors of chronic bronchitis in COPD: A cross sectional analysis of the COPDGene study. *Respir Res.* 2014;15:52.
36. Lun HM, et al. Investigation of the upper airway anatomy with ultrasound. *Ultrasound Q.* 2016;32(1):86-92.
37. Ohtsuka R, et al. Histological characteristics of respiratory system in Brown Norway rat. *Exp Anim.* 1997;46:127-133.
38. Bonvin E, et al. Congenital tracheal malformation in cystic fibrosis transmembrane conductance regulator-deficient mice. *J Physiol.* 2008;586(13):3231-3243.
39. Diwakar A, et al. Sonographic evidence of abnormal tracheal cartilage ring structure in cystic fibrosis. *Laryngoscope.* 2015;125(10):2398-2404.
40. Risso K, et al. COPD in HIV-infected patients: CD4 cell count highly correlated. *PLoS One.* 2017;12(1):e0169359.
41. Tashkin DP, et al. Long-term efficacy of tiotropium in relation to smoking status in the UPLIFT trial. *Eur Respir J.* 2010;35(2):287-294.
42. Ishak A, Everard ML. Persistent and recurrent bacterial bronchitis-a paradigm shift in our understanding of chronic respiratory disease. *Front Pediatr.* 2017;5:19.
43. Matsumoto K, Inoue H. Viral infections in asthma and COPD. *Respir Investig.* 2014;52(2):92-100.
44. Retamales I, et al. Amplification of inflammation in emphysema and its association with latent adenoviral infection. *Am J Respir Crit Care Med.* 2001;164(3):469-473.
45. Gingo MR, et al. Pulmonary symptoms and diagnoses are associated with HIV in the MACS and WIHS cohorts. *BMC Pulm Med.* 2014;14:75.
46. Nakamura, H., et al. The prevalence of airway obstruction among Japanese HIV-positive male patients compared with general population; a case-control study of single center analysis. *J Infect Chemother.* 2014; 20(6):361-364.

## FIGURES



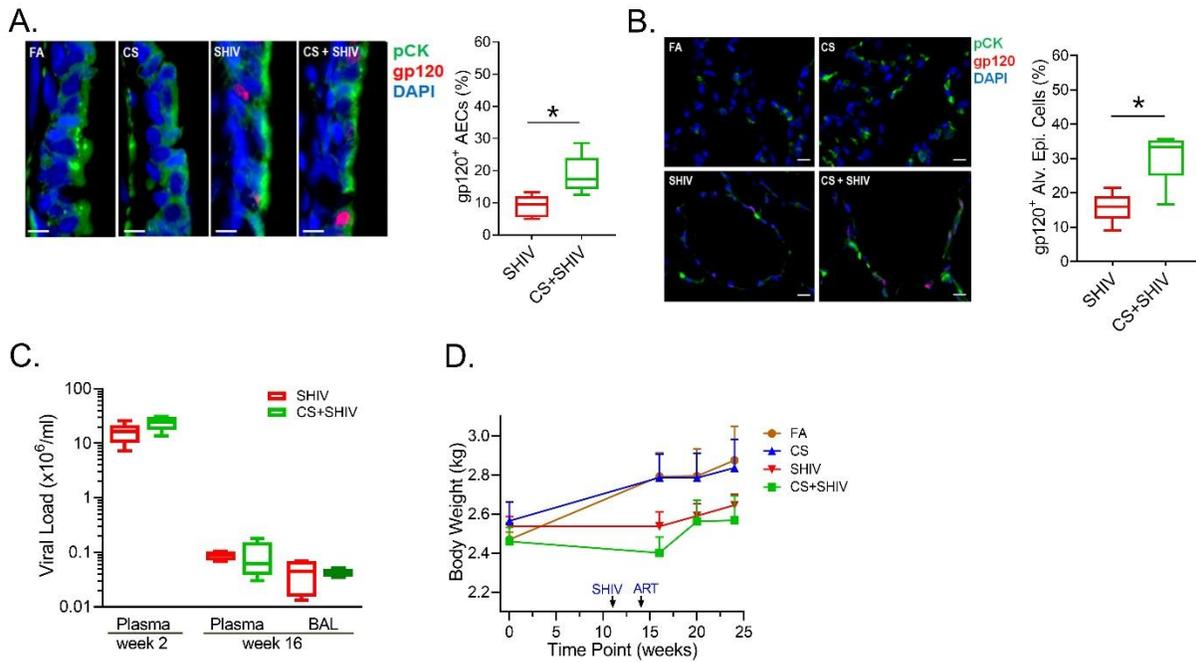

**Figure 1. CS increases the number of gp120-immunopositive lung epithelial cells in SHIV-infected and cART-treated cynomolgus macaques.** Formalin-fixed and paraffin-embedded (FFPE) lung tissue sections (5 $\mu$ ) from each group were immunostained for the epithelial cell marker, pan-cytokeratin (pCK) and for HIV-gp120. **(A)** Representative micrographs of bronchial airway epithelial cells (AECs) showing pCK (green) and HIV-gp120 (red) immunopositivity along with the DAPI-stained nuclei (blue) from each group, scale – 5  $\mu$ ; percentages of gp120<sup>+</sup> AECs were quantified. **(B)** Micrographs of alveolar region showing pCK (green) and HIV-gp120 (red) immunopositivity from each group, scale – 10  $\mu$  and the percentage of gp120<sup>+</sup> alveolar epithelial cells were quantified. Data for **A** and **B** shown as mean $\pm$ SEM with n=7/group with \*p $\leq$ 0.05 from Student's *t*-test. **(C)** Viral titers in the plasma and in the plasma and bronchoalveolar lavage (BAL) of SHIV and CS+SHIV-exposed animals at weeks 2 and 16 post infection, respectively. **(D)** Body weights of macaques at the baseline and at indicated times during the experiment. (n=4-7/group; data shown as mean  $\pm$  SEM).



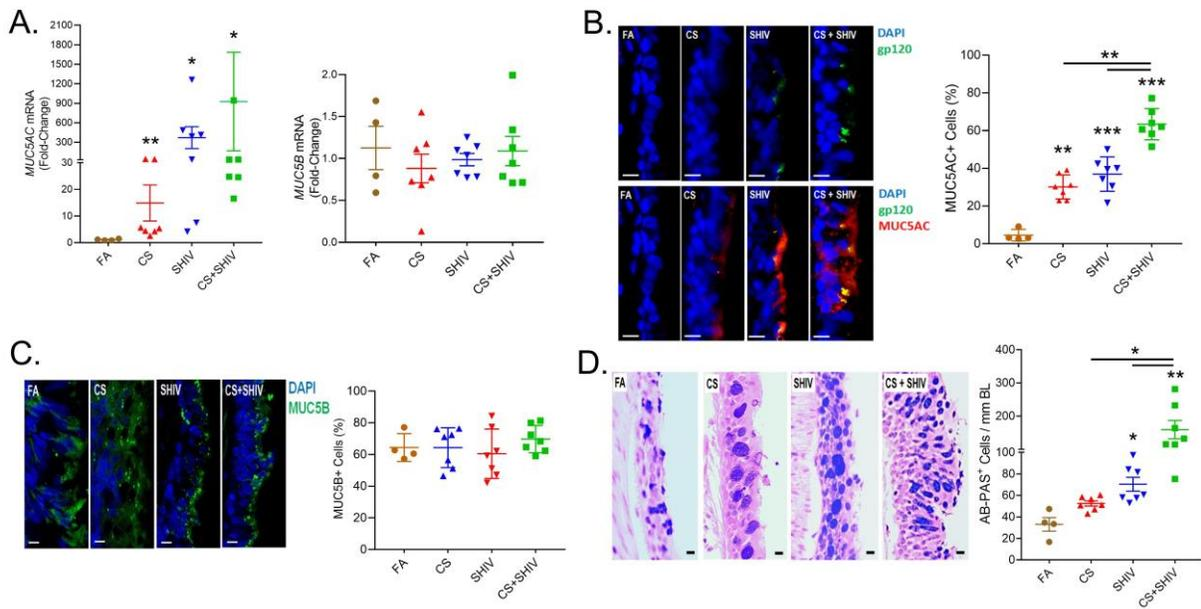

**Figure 2. CS exposure and SHIV infection synergistically induce mucous cell hyperplasia and MUC5AC mucin expression.** (A) Quantification of secretory mucin *MUC5AC* and *MUC5B* mRNA levels in each group. RNA was isolated from frozen lung tissues and assessed using real-time qRT-PCR. (B) Micrographs of small airways showing MUC5AC (red) and HIV-gp120 (green) immunopositivity from each group, scale – 5  $\mu$ , and the percentage of MUC5AC+ epithelial cells. (C) Micrographs of small airways showing MUC5B (green) immunopositivity from each group, scale – 5  $\mu$ , and the percentage of MUC5B+ epithelial cells. (D) Representative micrographs of small airways showing mucopolysaccharides stained with AB-PAS; scale – 5  $\mu$  and AB-PAS+ cells were quantified per unit length (mm) of basal lamina (BL). Data shown as mean  $\pm$  SEM with n=4-7/group and analyzed by 1-way ANOVA; \*p $\leq$ 0.05; \*\*p<0.01; \*\*\*p<0.001.



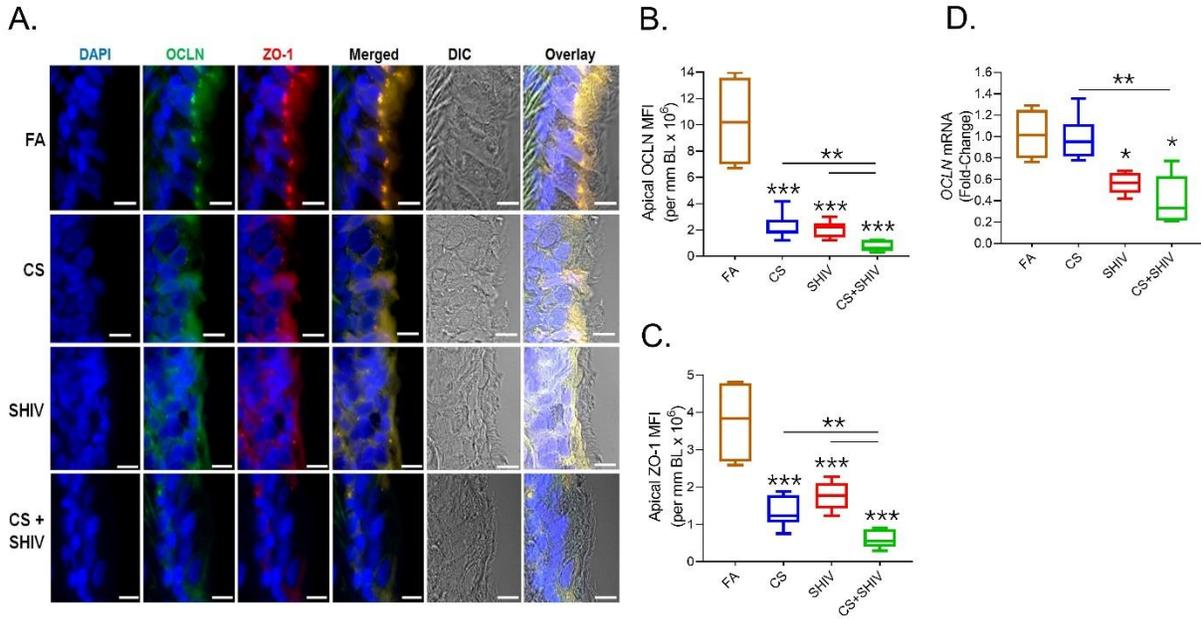

**Figure 3. CS and SHIV independently and additively impair the lung epithelial tight junctions.** (A) Representative micrographs of small airways showing tight junction proteins occludin (OCLN, green) and ZO-1 (red) along with the DIC (Differential Interference Contrast) imaging, scale – 5  $\mu$ . Quantification of apical OCLN (B) and ZO-1 (C) were assessed by measuring mean fluorescence intensity (MFI) per mm basal lamina (BL) in each group. (D) Quantification of *OCLN* mRNA levels in each group was determined by qRT-PCR. Data in B-D shown as mean  $\pm$  SEM with n=4-7/group and analyzed by 1-way ANOVA; \*p $\leq$ 0.05; \*\*p<0.01; \*\*\*p<0.001.



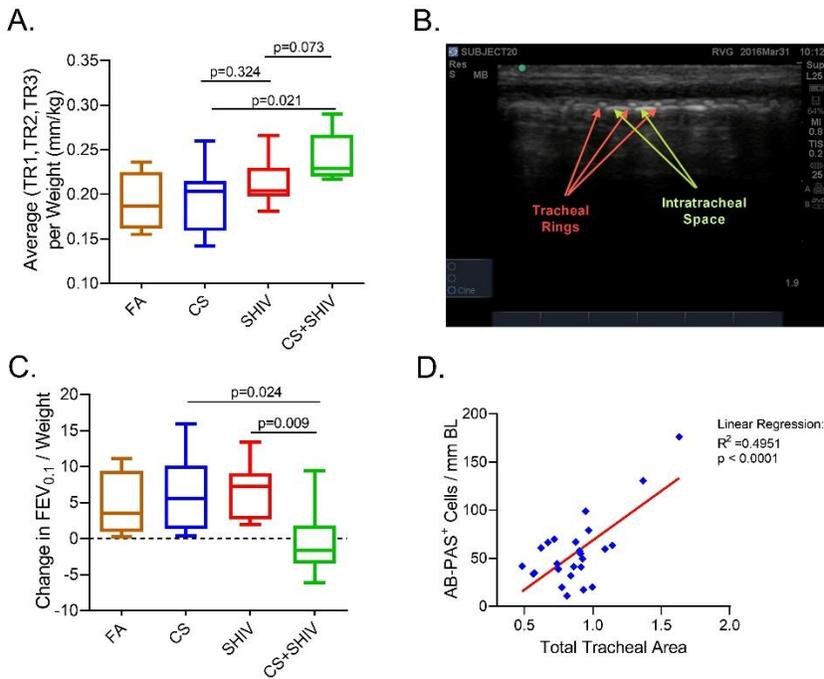

**Figure 4. CS exposure and SHIV infection synergistically reduce lung function while augmenting upper airway wall thickness. (A)** Changes in lung function parameters as determined by measuring FEV<sub>0.1</sub> at baseline before the exposures and compared to the FEV<sub>0.1</sub> values at 1 week prior to sacrifice. **(B)** Representative ultrasonograph of upper airways showing the extrathoracic tracheal wall rings (TR1, TR2 and TR3) whose thickness was measured by ultrasound imaging. **(C)** Quantification of mean tracheal ring thickness among different treatment group show synergistic effect of CS and SHIV exposure. Data in **A** and **C** shown as mean  $\pm$  SEM with n=4-7/group and analyzed by 1-way ANOVA. **(D)** Linear regression analysis between airway mucous cell numbers/mm basal lamina (BL) and mean tracheal wall thickness (TR1 + TR2 + TR3) of all twenty-five animals.